



Histopathology and Cytology Laboratory: The Cornerstone of Accurate Diagnosis in Modern Medical Practice

Amnah Ahmed Omer Al-Khateeb⁽¹⁾, Shamaa Qassem Asseri⁽¹⁾, Noha Khalid Nooh⁽¹⁾, Alaa Hleel Alharbi⁽¹⁾, Suzan Shafeeq Alkhateeb⁽²⁾, Jehan Abdulmajeed Alwahidi⁽³⁾, Raneem Rashad Ashour⁽³⁾, Kolod Abdulaziz Bokari⁽³⁾, Khaled Ibrahim Alghamdi⁽³⁾, Hatim Abdullah Alshahri⁽³⁾

⁽¹⁾ Laboratory Technician, King Abdullah Medical Complex, Jeddah, Saudi Arabia

⁽²⁾ Laboratory Specialist, Al-Thager General Hospital, Jeddah, Saudi Arabia

⁽³⁾ Laboratory Specialist, King Abdullah Medical Complex, Jeddah, Saudi Arabia

Abstract

Background: Histopathology and cytology are pivotal diagnostic disciplines that utilize microscopic analysis of tissues and cells to detect diseases, including cancers and inflammatory conditions. **Aim:** This article aims to provide a comprehensive overview of the techniques, processes, and quality control measures employed in histopathology and cytology laboratories. **Methods:** A detailed review of histopathological and cytological procedures, including specimen preparation, fixation, processing, embedding, sectioning, staining, and quality assurance protocols, was conducted based on established guidelines and literature. **Results:** The study outlines key techniques such as routine histopathology, frozen section analysis, immunohistochemistry, special staining, and cytology, emphasizing their role in accurate diagnosis. Fixation with 10% neutral buffered formalin, tissue processing with automated systems, and precise sectioning (3–5 µm) ensure high-quality slides. Quality control measures, including proper labeling and standardized protocols, minimize errors. **Conclusion:** Histopathology and cytology laboratories are essential for precise disease diagnosis, leveraging advanced techniques and rigorous quality control to enhance patient outcomes.

Keywords: Histopathology, Cytology, Tissue Processing, Fixation, Quality Control

1. Introduction

The histopathology and cytology laboratory serves as a fundamental pillar in modern medical diagnostics, providing critical insights into disease processes through the meticulous examination of tissue and cellular samples. These laboratories utilize a suite of advanced techniques, including routine histopathology, frozen section analysis, immunohistochemistry (IHC), special staining methods, and cytological evaluations, all conducted under stringent quality control standards to ensure diagnostic accuracy (Adyanthaya & Jose, 2013). By analyzing tissues and cells at a microscopic level, histopathology and cytology uncover structural and cellular changes associated with pathological conditions such as pre-cancerous lesions, malignancies, inflammatory diseases, and infections (Bancroft & Gamble, 2008). This detailed examination enables pathologists to deliver precise diagnoses, which are essential for guiding clinicians in formulating effective therapeutic strategies and improving patient outcomes (Rao et al., 2016). The integration of cutting-edge technologies and rigorous protocols underscores the indispensable role of these

laboratories in contemporary healthcare, making them vital to the diagnostic process (Natzke, 2023).

This article aims to provide a comprehensive exploration of the methodologies, processes, and quality assurance measures employed in histopathology and cytology laboratories. It delves into the technical intricacies of specimen preparation, processing, and analysis, while highlighting the importance of quality control in ensuring reliable results (Lott et al., 2015). By elucidating the scope and significance of these disciplines, the article underscores their critical contribution to medical diagnostics and patient care.

Definitions and Scope

Histopathology

Histopathology is the scientific discipline dedicated to the microscopic examination of diseased tissues to identify structural and cellular alterations indicative of pathological states. This field is particularly crucial for diagnosing conditions such as pre-cancerous and cancerous lesions, as well as inflammatory and degenerative diseases. By studying tissue architecture and cellular morphology, histopathologists can pinpoint the underlying causes of disease, providing essential diagnostic information

that informs clinical management (Alturkistani et al., 2015). For instance, histopathological analysis can distinguish between benign and malignant tumors, assess the extent of disease progression, and guide treatment decisions (Hamza et al., 2018). The process involves a series of meticulously controlled steps, from tissue fixation to staining, to ensure that the microscopic images accurately reflect the tissue's pathological state (Bancroft & Gamble, 2008).

Cytology

Cytology, in contrast, focuses on the examination of individual cells, typically obtained from fluid samples, scrapings, or aspirations. This discipline is widely employed for screening and diagnosing conditions such as cancers, infections, and other cellular abnormalities. Cytological techniques, including Pap smears and fine-needle aspirations (FNAs), are minimally invasive, making them valuable for early detection and monitoring of diseases (Patel et al., 2023). For example, Pap smears are routinely used to screen for cervical cancer, while FNAs are employed to evaluate suspicious masses in organs such as the thyroid or breast (da Cunha Santos et al., 2018). By analyzing cellular features such as size, shape, and nuclear characteristics, cytologists can identify abnormalities that may indicate malignancy or other pathological processes, facilitating timely intervention (Pitman & Layfield, 2014).

Services Offered by the Histopathology and Cytology Laboratory

Histopathology and cytology laboratories provide a diverse array of diagnostic services, each designed to address specific clinical requirements. These services encompass routine histopathology, frozen section analysis, immunohistochemistry, special staining techniques, and cytology, each playing a distinct role in the diagnostic process (Sahabi et al., 2019; Ramos-Vara, 2017). Below is a detailed examination of these services, with a particular focus on routine histopathology and its associated processes.

Routine Histopathology

Routine histopathology involves the systematic processing and microscopic examination of tissue samples to diagnose diseases. This process is the backbone of histopathological diagnostics, encompassing multiple stages, from specimen collection to final analysis. Each stage requires precision and adherence to standardized protocols to ensure diagnostic accuracy (Lott et al., 2015).

Specimen Labeling and Receiving Guidelines

Accurate specimen labeling is paramount to prevent diagnostic errors, which could have severe consequences for patient care. According to the College of American Pathologists (CAP) guidelines, each specimen must be labeled with critical identifiers to ensure traceability and accuracy (Lott et al., 2015). These include the patient's full name, medical record number, the anatomic site of the specimen, and placement of the label directly on the container, not the

cap, to avoid mix-ups during handling (Boulos & Attieh, 2024). Requisition forms, whether in written or electronic format, must accompany the specimen and include essential details such as the specimen's name, type, and site, along with pertinent clinical history. Additionally, the form should document the date and time of collection and the time when the fixative was added, known as the cold ischemic time. The cold ischemic time, defined as the interval between tissue removal from the body and the initiation of fixation, should ideally be less than 1 hour to preserve nucleic acids and proteins, which are critical for accurate molecular and histological analyses (Kanai et al., 2018).

Types of Biopsy Procedures

Histopathology laboratories are equipped to process a diverse array of biopsy types, each meticulously selected to address specific diagnostic needs based on the clinical context, lesion location, and diagnostic objectives. These procedures are designed to obtain tissue samples that accurately represent the pathological process, enabling pathologists to provide precise diagnoses (D'Angelo & Mejabi, 2016). The choice of biopsy technique depends on factors such as the size, depth, and accessibility of the lesion, as well as the suspected pathology. Below is a detailed exploration of the primary biopsy types processed in histopathology laboratories, highlighting their applications, advantages, and procedural considerations.

Needle Biopsy

The needle biopsy is a minimally invasive procedure that employs a thin, hollow needle to extract a small core of tissue from a lesion, typically located in deep-seated organs or tissues such as the liver, kidney, or breast. This technique is particularly valuable for sampling areas that are difficult to access surgically, minimizing patient discomfort and recovery time. Needle biopsies are often performed under local anesthesia, and the procedure can be guided by imaging modalities such as ultrasound or computed tomography (CT) to enhance precision (D'Angelo & Mejabi, 2016). The resulting tissue core is small but sufficient for histopathological analysis, making it an effective diagnostic tool for conditions like tumors or inflammatory lesions (Bancroft & Gamble, 2008).

Excisional Biopsy

An excisional biopsy involves the complete removal of a lesion or mass, serving both diagnostic and therapeutic purposes. This procedure is typically employed when the goal is to excise the entire pathological tissue, such as in the case of suspected skin cancers or small tumors. Performed under local or general anesthesia, excisional biopsies allow pathologists to examine the entire lesion, including its margins, to assess whether the disease has been fully removed. This is particularly critical in cancer diagnostics, where margin assessment determines whether further surgical intervention is necessary

(Hamza et al., 2018). The comprehensive nature of excisional biopsies makes them a cornerstone of histopathological evaluation for definitive diagnoses (Boulos & Attieh, 2024).

Shave or Punch Biopsy

Shave and punch biopsies are commonly used in dermatology to obtain superficial or small tissue samples from skin lesions. A shave biopsy involves slicing off a thin layer of skin with a scalpel or razor, typically for superficial lesions like basal cell carcinoma or benign growths. In contrast, a punch biopsy uses a circular tool to extract a small, cylindrical core of skin, penetrating deeper into the dermis for conditions such as melanoma or inflammatory dermatoses. Both techniques are quick, performed under local anesthesia, and provide adequate tissue for histopathological examination, making them ideal for outpatient settings (Alturkistani et al., 2015).

Endoscopic Biopsy

Endoscopic biopsies are performed using an endoscope, a flexible tube equipped with a camera and biopsy tools, to collect tissue from internal organs such as the gastrointestinal tract, respiratory system, or bladder. This technique is widely used to investigate conditions like inflammatory bowel disease, esophageal cancer, or lung abnormalities. The endoscope allows direct visualization of the target area, enabling precise sampling of suspicious lesions. Endoscopic biopsies are minimally invasive, reducing the need for open surgery, and provide critical diagnostic information for conditions affecting mucosal surfaces (Bancroft & Gamble, 2008).

Image-Guided Biopsy

Image-guided biopsies leverage advanced imaging technologies, such as ultrasound, CT, or magnetic resonance imaging (MRI), to target specific areas with high precision. This technique is particularly useful for lesions located in deep or inaccessible regions, such as the brain, lungs, or pancreas. By guiding the biopsy needle to the exact location of the abnormality, imaging ensures that the sample is representative of the pathological process,

reducing the risk of sampling errors (Lott et al., 2015). Image-guided biopsies are essential for diagnosing conditions like metastatic cancer or deep-seated infections, offering a balance of accuracy and minimal invasiveness (D'Angelo & Mejabi, 2016).

Bone Marrow Aspiration Biopsy

Bone marrow aspiration biopsies are specialized procedures used to evaluate hematological disorders, such as leukemia, lymphoma, or myelodysplastic syndromes. This technique involves inserting a needle into the bone marrow, typically in the pelvic bone or sternum, to aspirate a sample of marrow cells or extract a core of marrow tissue. The samples are analyzed for cellularity, morphology, and molecular markers, providing critical insights into blood-related diseases (Carson & Lott, 2009). Bone marrow biopsies are performed under local or sedation anesthesia and require careful handling to preserve the delicate cellular structure for histopathological and cytological evaluation (Bancroft & Gamble, 2008).

Liquid Biopsy

Liquid biopsies represent a cutting-edge, non-invasive approach to cancer diagnostics, analyzing circulating tumor cells (CTCs), cell-free DNA (cfDNA), or other biomarkers in the blood. Unlike traditional biopsies, liquid biopsies do not require tissue extraction, making them ideal for monitoring disease progression, detecting recurrence, or assessing treatment response in cancers like lung, breast, or colorectal cancer. By identifying genetic mutations or tumor-specific markers in the bloodstream, liquid biopsies provide valuable diagnostic and prognostic information, particularly in cases where tissue biopsies are impractical or risky (da Cunha Santos et al., 2018).

Each biopsy type is carefully selected to ensure that the tissue sample is representative of the disease process, enabling accurate histopathological analysis. The choice of procedure is guided by the clinical presentation, anatomical considerations, and the need for molecular or histological data, ensuring optimal diagnostic outcomes (Table 1 & Figure 1).

Table 1: Types of Biopsy Procedures and Their Applications

Biopsy Type	Description	Primary Applications
Needle Biopsy	Extracts small tissue core using a needle, minimally invasive.	Deep-seated lesions (e.g., liver, kidney)
Excisional Biopsy	Complete removal of a lesion or mass.	Diagnostic and therapeutic for tumors
Shave or Punch Biopsy	Obtains superficial or small tissue samples.	Skin lesions (e.g., basal cell carcinoma)
Endoscopic Biopsy	Collects tissue via an endoscope.	Gastrointestinal, respiratory tract evaluation
Image-Guided Biopsy	Uses imaging (ultrasound, CT) for precise targeting.	Deep or inaccessible lesions
Bone Marrow Aspiration Biopsy	Samples bone marrow from pelvic bone or sternum.	Hematological disorders (e.g., leukemia)
Liquid Biopsy	Analyzes circulating tumor cells or DNA from blood.	Non-invasive cancer monitoring

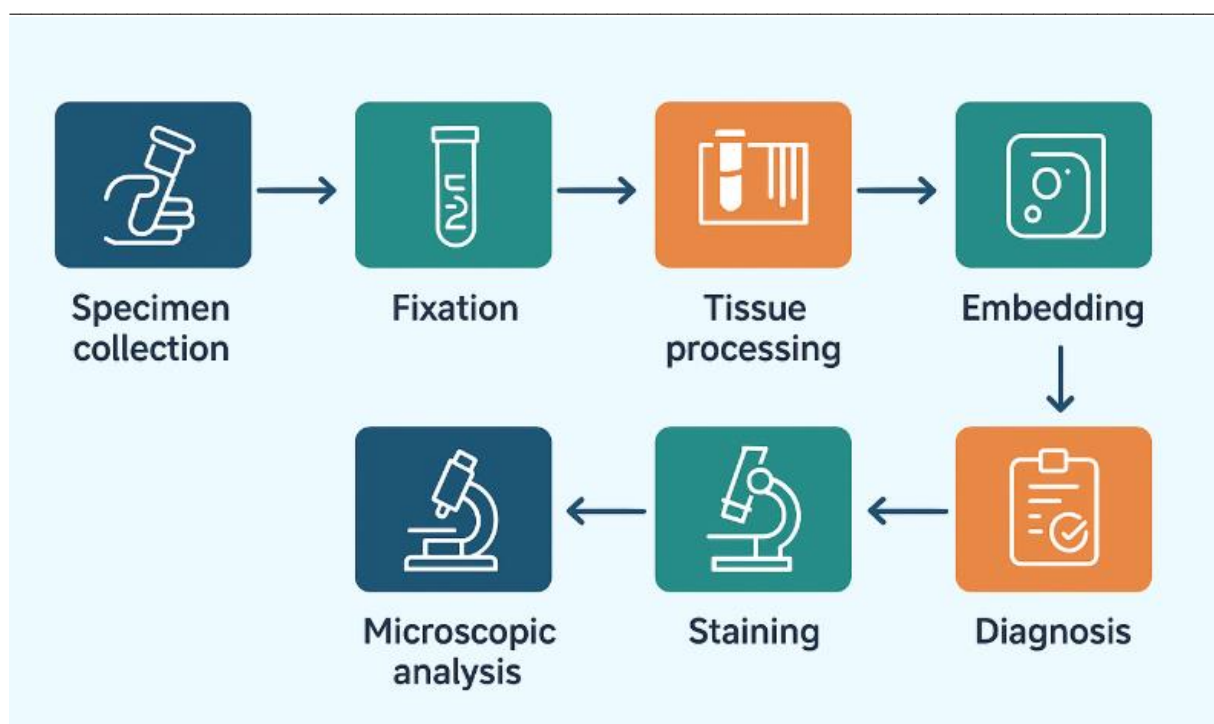

Figure 1 – Workflow of Histopathology Laboratory

Fixative Media

In histopathology, the choice of fixative media is critical for preserving tissue morphology and enabling accurate microscopic analysis. The standard fixative used in most histopathology laboratories is 10% neutral buffered formalin (NBF) with a pH of 7.0, which strikes an optimal balance between tissue preservation and compatibility with subsequent processing steps (Carson & Lott, 2009). NBF is effective in cross-linking proteins, stabilizing cellular structures, and preventing degradation, making it the gold standard for routine histopathological work. The duration of fixation varies depending on the tissue type to ensure adequate penetration and preservation without compromising tissue integrity. A minimum fixation time of 6 hours is required to allow sufficient protein cross-linking, while the maximum is typically 24–36 hours to avoid over-hardening, which can hinder sectioning and staining (Carson & Lott, 2009). For tissues with high fat content, such as adipose tissue, fixation may be extended up to 48 hours to ensure complete penetration of the fixative. Breast tissue, which is often subjected to molecular profiling for biomarkers like HER2 and hormone receptors, requires a fixation window of 6–72 hours to preserve these critical diagnostic markers, as recommended by the College of American Pathologists (Lott et al., 2015).

Decalcification of Bony Tissue

Decalcification is a critical preparatory step for bony tissues in histopathology, aimed at removing calcium deposits to facilitate sectioning and microscopic examination. Bony tissues, such as those obtained from bone marrow biopsies or orthopedic specimens, are inherently hard due to their high

mineral content, primarily calcium phosphate. This hardness makes them resistant to the thin sectioning required for histological analysis. Decalcification softens these tissues by dissolving calcium deposits, enabling the creation of thin, uniform slices suitable for staining and microscopic evaluation. The most commonly used decalcifying agents are strong acids, such as hydrochloric acid or nitric acid, due to their rapid action in breaking down calcium salts (Scott et al., 2022). However, these acids can damage nucleic acids (DNA and RNA), which are critical for molecular studies, particularly in diagnosing conditions like bone marrow malignancies (Carson & Lott, 2009). Over-decalcification poses a significant risk, as it can distort tissue morphology, leading to artifacts that obscure cellular details and compromise diagnostic accuracy. Conversely, under-decalcification leaves residual calcium, making sectioning difficult and resulting in poor-quality slides. To mitigate the effects of acidic agents, thorough rinsing of the decalcified tissue with water is essential to remove residual acids, which could otherwise interfere with subsequent staining or molecular analyses (Bancroft & Gamble, 2008). Careful monitoring of the decalcification process, including regular testing of tissue softness, ensures optimal results while preserving tissue integrity for accurate histopathological evaluation.

The choice of decalcifying agent and the duration of the process depend on the size, density, and type of bony tissue, as well as the diagnostic requirements. For instance, small bone marrow biopsies may require less aggressive decalcification compared to larger cortical bone samples. Alternative agents, such as chelating solutions (e.g., EDTA), are

sometimes used when preservation of nucleic acids is a priority, as they are less destructive to molecular structures, though they act more slowly than strong acids (Metovic et al., 2018). The decalcification process must be carefully balanced to achieve sufficient softening without compromising the tissue’s histological or molecular integrity, making it a critical

step in the preparation of bony specimens for histopathological analysis (Bancroft & Gamble, 2008). By carefully controlling these factors, histopathology laboratories ensure that tissue samples are optimally preserved, enabling accurate microscopic analysis and reliable diagnostic outcomes (Table 2).

Table 2: Factors Affecting Fixation and Their Optimal Parameters

Factor	Optimal Parameter	Impact of Deviation
pH	6.0–8.0	Acidic/alkaline conditions reduce fixation efficiency
Osmolality	Isotonic to tissue	Swelling (hypotonic) or shrinkage (hypertonic)
Fixative Volume	10:1 fixative-to-tissue ratio	Uneven fixation, tissue degradation
Formalin Concentration	10% NBF	Shrinkage/brittleness (high) or poor preservation (low)
Temperature	15–25°C	Degradation (high) or slow penetration (low)
Duration of Fixation	6–48 hours (tissue-dependent)	Hardening (over) or poor preservation (under)

Tissue Grossing

Tissue grossing is a pivotal step in histopathology that involves the macroscopic examination and preparation of surgical specimens by pathologists or trained laboratory technicians. This process is essential for obtaining diagnostic information and preparing tissue for subsequent microscopic analysis. The primary objectives of grossing, as outlined by the College of American Pathologists, include documenting the specimen’s characteristics, preparing thin slices for processing, and assessing surgical margins (Lott et al., 2015). During grossing, the pathologist carefully examines the specimen to record its size, shape, color, weight, and consistency, providing a comprehensive description that informs the diagnostic process (Boulos & Attieh, 2024). These observations help identify gross abnormalities, such as tumors, necrosis, or inflammation, which guide the selection of tissue sections for further analysis (D’Angelo & Mejabi, 2016).

Another critical aspect of grossing is the preparation of thin tissue slices, typically 3–4 mm in thickness, to facilitate processing and staining. These slices must be representative of the pathological process, capturing areas of interest such as lesions or margins. In cancer cases, assessing surgical margins is particularly important to determine whether the entire lesion has been excised, as residual disease may necessitate additional surgery or treatment (Hamza et al., 2018). Grossing requires precision and expertise to ensure that the sampled tissue accurately reflects the disease process, as improper sampling can lead to missed diagnoses or incomplete margin assessments (D’Angelo & Mejabi, 2016). The process is performed under controlled conditions, often using specialized tools like scalpels and rulers, to maintain tissue integrity and ensure consistency in slice thickness. By providing a detailed macroscopic evaluation and

preparing optimal tissue samples, grossing lays the foundation for accurate histopathological diagnosis (Boulos & Attieh, 2024).

Tissue Processing

Tissue processing is a multi-step procedure that transforms fixed tissue into a form suitable for embedding and sectioning, enabling microscopic examination. This process comprises four main stages: fixation, dehydration, clearing, and infiltration, each designed to preserve tissue structure and prepare it for histological analysis. The first stage, fixation, uses 10% neutral buffered formalin (NBF) to stabilize tissue by cross-linking proteins, preventing autolysis and putrefaction (Carson & Lott, 2009). This step ensures that cellular and structural details remain intact for subsequent analysis. Dehydration follows, removing water from the tissue using a series of graded alcohols (50%, 70%, 80%, 95%, and 100% ethanol). This gradual process prevents tissue shrinkage and prepares the tissue for the next stage (Bancroft & Gamble, 2008). Clearing involves the use of xylene, a clearing agent miscible with both alcohol and paraffin, to transition the tissue from the aqueous environment of dehydration to the paraffin-based infiltration phase. Finally, infiltration embeds the tissue in paraffin wax, which has a melting point of 58–65°C, hardening it to allow thin sectioning for staining and diagnosis (Bancroft & Gamble, 2008).

Modern histopathology laboratories rely on automated tissue processors, which are available in two main types: tissue-transfer processors, where specimens are moved between containers of processing fluids, and fluid-transfer processors, where specimens remain in a single chamber while fluids are pumped in and out. These automated systems enhance efficiency, reduce manual handling errors, and ensure standardization, resulting in higher-quality tissue samples (Natzke, 2023). By streamlining the processing workflow, automated processors improve

turnaround times and support consistent diagnostic outcomes, making them indispensable in high-volume laboratories (Natzke, 2023).

Tissue Embedding

Tissue embedding is a crucial step in histopathology that involves orienting and encasing tissue specimens in a solid medium, typically paraffin wax, to create tissue blocks suitable for sectioning. Proper embedding ensures that the tissue is correctly positioned, allowing pathologists to examine the area of interest efficiently during microscopic analysis (Sy & Ang, 2018). The process begins with selecting a mold appropriate for the specimen's size to ensure uniform embedding. Molten paraffin is added to the mold using a paraffin reservoir, creating a supportive base. The tissue is then transferred to the mold using warm forceps, oriented cut side down as indicated by the cassette to ensure the correct plane of sectioning. Tamperers are used to gently press the tissue flat, preventing air bubbles and ensuring even embedding. The mold is transferred to a cold plate to stabilize the tissue, and the labeled cassette is placed on top of the mold. After further cooling on the cold plate, the paraffin solidifies, forming a tissue block. Excess wax is trimmed from the block to create a neat, uniform surface for microtomy, ensuring high-quality sections for staining and analysis. This meticulous process is essential for producing tissue blocks that yield accurate and reproducible histological results (Sy & Ang, 2018).

Tissue Sectioning

Tissue sectioning involves cutting thin, uniform slices of embedded tissue, typically 3–5 μm thick, to prepare them for staining and microscopic examination. This process is critical for preserving tissue morphology and cellular details, enabling pathologists to make accurate diagnoses. The rotary microtome is the most commonly used device in histopathology laboratories due to its precision and versatility, though specialized microtomes, such as cryo-microtomes for frozen sections or laser microtomes for advanced applications, are used for specific purposes (Ibrahim et al., 2023). The sectioning process begins by securing the paraffin block in the microtome's block holder. The blade is inserted and adjusted to a clearance angle of 3–8° and a slope of 90° to ensure optimal cutting. Excess wax is trimmed from the block at a thickness of 10–15 μm to expose the tissue surface, with the block kept cold to facilitate cutting. Sections are then cut at 3–5 μm for routine analysis, producing straight ribbons of tissue that are floated on a water bath maintained at 37–45°C to spread the sections evenly. These sections are mounted onto labeled slides and bonded in a 65°C oven or slide heater for 30 minutes to melt the wax slightly and secure the tissue to the slide (Ibrahim et al., 2023).

Certain tissues require specific section thicknesses to optimize visualization of their unique features. For example, renal tissues are sectioned at 1–

3 μm to highlight glomerular structures, bone marrow at 2–3 μm to assess cellularity, nerve tissues for histochemical staining at 6–15 μm to visualize nerve fibers, and amyloid-containing tissues at 6–12 μm to demonstrate amyloid deposits. These variations ensure that the sections are tailored to the diagnostic requirements of the tissue type, enhancing the accuracy of histopathological evaluation (Ibrahim et al., 2023).

Routine Tissue Staining

Routine tissue staining in histopathology is performed to highlight and differentiate tissue components, making them visible under a microscope. The standard staining method is Hematoxylin and Eosin (H&E), widely used due to its ability to provide clear contrast between cellular structures. Hematoxylin, a basic dye, stains acidic structures, such as cell nuclei, a purplish-blue color, while eosin, an acidic dye, stains basic structures, such as cytoplasm, pink or red. The staining process involves three key steps: dewaxing, where xylene is used to remove paraffin from the tissue sections, allowing staining solutions to penetrate; staining, where hematoxylin and eosin are applied sequentially to highlight tissue components; and dehydration, which uses graded alcohols to remove water and ethanol, preventing water bubbles that could obscure microscopic observation. This process ensures that tissue sections are suitable for detailed microscopic analysis, enabling pathologists to identify pathological changes with high clarity (Santangelo et al., 2020; Wu et al., 2021).

Tissue Mounting and Covering

Tissue mounting and covering are final steps in slide preparation, designed to protect the stained tissue and ensure clear microscopic observation. The process involves applying a mounting medium, typically D.P.X (Distrene, Plasticizer, Xylene), which binds the specimen slide to the coverslip, creating a durable and optically clear preparation. D.P.X protects the tissue from environmental damage, such as dust or moisture, and enhances the refractive properties of the slide, improving visualization under the microscope. This step is critical for preserving the stained tissue during storage and handling, ensuring that the slide remains intact for future reference or review. By providing a stable and transparent medium, mounting with D.P.X supports accurate and reproducible histopathological analysis (Bancroft & Gamble, 2008).

Conclusion

Histopathology and cytology laboratories are indispensable components of modern medical diagnostics, providing critical insights into disease processes through the meticulous analysis of tissue and cellular samples. By employing advanced techniques such as routine histopathology, frozen section analysis, immunohistochemistry, special staining, and cytological evaluations, these laboratories deliver precise and timely diagnoses that

guide clinical decision-making. The rigorous processes of specimen preparation, including fixation, processing, embedding, sectioning, and staining, are underpinned by stringent quality control measures to ensure accuracy and reliability. Innovations such as automated tissue processors and standardized protocols have enhanced efficiency and consistency, while adherence to guidelines from authoritative bodies like the College of American Pathologists ensures high-quality outcomes. These disciplines not only facilitate the early detection and characterization of diseases, such as cancers and inflammatory conditions, but also support personalized treatment strategies, ultimately improving patient care and outcomes. As technology continues to advance, histopathology and cytology laboratories will remain at the forefront of diagnostic medicine, driving precision and excellence in healthcare delivery.

References

1. Adyanthaya, S., & Jose, M. (2013). Quality and safety aspects in histopathology laboratory. *Journal of Oral and Maxillofacial Pathology*, 17(3), 402-407. <https://doi.org/10.4103/0973-029X.125207>
2. Alturkistani, H. A., Tashkandi, F. M., & Mohammedsaleh, Z. M. (2015). Histological stains: a literature review and case study. *Global journal of health science*, 8(3), 72. <https://doi.org/10.5539/gjhs.v8n3p72>
3. Bancroft, J. D., & Gamble, M. (Eds.). (2008). *Theory and practice of histological techniques*. Elsevier health sciences.
4. Boulos, F., & Attieh, M. (2024). Handling Surgical Specimens to Decrease Errors in Pathology. In *Principles of Perioperative Safety and Efficiency* (pp. 155-167). Cham: Springer International Publishing. https://doi.org/10.1007/978-3-031-41089-5_10
5. Carson, F. L., & Lott, R. L. (2009). Fixation and processing. *Histological Preparations: Common Problems and Their Solutions*. Northfield, CAP Press and Publications.
6. da Cunha Santos, G., Saieg, M. A., Troncone, G., & Zeppa, P. (2018). Cytological preparations for molecular analysis: a review of technical procedures, advantages and limitations for referring samples for testing. *Cytopathology*, 29(2), 125-132. <https://doi.org/10.1111/cyt.12534>
7. D'Angelo, R., & Mejabi, O. (2016). Getting it right for patient safety: specimen collection process improvement from operating room to pathology. *American journal of clinical pathology*, 146(1), 8-17. <https://doi.org/10.1093/ajcp/aqw057>
8. Fond, G., Nemani, K., Etchecopar-Etchart, D., Loundou, A., Goff, D. C., Lee, S. W., ... & Boyer, L. (2021). Association between mental health disorders and mortality among patients with COVID-19 in 7 countries: a systematic review and meta-analysis. *JAMA psychiatry*, 78(11), 1208-1217. [doi:10.1001/jamapsychiatry.2021.2274](https://doi.org/10.1001/jamapsychiatry.2021.2274)
9. Hamza, A., Alrajjal, A., Edens, J., Khawar, S., Khurram, M. S., Szpunar, S., & Bonnett, M. (2018). Utility of additional tissue sections in surgical pathology. *International Journal of Surgical Pathology*, 26(5), 392-401. <https://doi.org/10.1177/1066896918755008>
10. Ibrahim, E. D. S., Abd Alla, A. E., El-Masarawy, M. S., Salem, R. A., Hassan, N. N., & Moustafa, M. A. (2023). Sulfoxaflo influences the biochemical and histological changes on honeybees (*Apis mellifera* L.). *Ecotoxicology*, 32(5), 674-681. <https://doi.org/10.1007/s10646-023-02677-0>
11. Kanai, Y., Nishihara, H., Miyagi, Y., Tsuruyama, T., Taguchi, K., Katoh, H., ... & Oda, Y. (2018). The Japanese Society of Pathology Guidelines on the handling of pathological tissue samples for genomic research: standard operating procedures based on empirical analyses. *Pathology international*, 68(2), 63-90. <https://doi.org/10.1111/pin.12631>
12. Khlelfa, O., Yahyaoui, A., Azaiz, M. B., Ncibi, A., Gazouani, E., Ammar, A., & Boulila, W. (2023, September). Interpretation of immunofluorescence slides by deep learning techniques: anti-nuclear antibodies case study. In *International Conference on Computational Collective Intelligence* (pp. 110-122). Cham: Springer Nature Switzerland. https://doi.org/10.1007/978-3-031-41774-0_9
13. Lott, R., Tunnicliffe, J., Sheppard, E., Santiago, J., Hladik, C., Nasim, M., ... & Movahedi-Lankarani, S. (2015). Practical guide to specimen handling in surgical pathology. *College of American Pathologists*, 1, 53.
14. Metovic, J., Bertero, L., Musuraca, C., Veneziano, F., Annaratone, L., Mariani, S., ... & Papotti, M. (2018). Safe transportation of formalin-fixed liquid-free pathology specimens. *Virchows Archiv*, 473(1), 105-113. <https://doi.org/10.1007/s00428-018-2383-4>
15. Muniz Partida, C., & Walters, E. (2023). A novel immunohistochemical protocol for paraffin embedded tissue sections using free-floating techniques. *Frontiers in Neuroanatomy*, 17, 1154568. <https://doi.org/10.3389/fnana.2023.1154568>
16. Natzke, V. F. (2023). *Investigation of a Novel Distance Learning Partnership Between Medical Laboratories and Technical Colleges in Training Medical Laboratory Technicians* (Doctoral dissertation, University of Wisconsin--Stout).

17. Patel, N., Bavikar, R., Buch, A., Kulkarni, M., Dharwadkar, A., & Viswanathan, V. (2023). A comparison of conventional Pap smear and liquid-based cytology for cervical cancer screening. *Gynecology and Minimally Invasive Therapy*, 12(2), 77-82. https://doi.org/10.4103/gmit.gmit_118_22
18. Pitman, M. B., & Layfield, L. J. (2014). Guidelines for pancreaticobiliary cytology from the Papanicolaou Society of Cytopathology: a review. *Cancer cytopathology*, 122(6), 399-411. <https://doi.org/10.1002/cncy.21427>
19. Ramos-Vara, J. A. (2017). Principles and methods of immunohistochemistry. *Drug Safety Evaluation: Methods and Protocols*, 115-128. https://doi.org/10.1007/978-1-4939-7172-5_5
20. Rao, S., Masilamani, S., Sundaram, S., Duvuru, P., & Swaminathan, R. (2016). Quality measures in pre-analytical phase of tissue processing: understanding its value in histopathology. *Journal of clinical and diagnostic research: JCDR*, 10(1), EC07. <https://doi.org/10.7860/JCDR/2016/14546.7087>
21. Sahabi, S. M., Mohammed, U., Abdullahi, K., Aminu, A., Ekochin, K. O., Kofi, A. B., ... & Samuel, A. A. (2019). Intraoperative Surgical Pathology Consultation (Frozen Section) in Resource-Limited Setting. *Annals of Tropical Pathology*, 10(2), 141-144. <https://www.ajol.info/index.php/atp/article/view/274201>
22. Santangelo, K. S., Schaefer, D. M., Leavell, S. E., & Priest, H. L. (2020). Special staining techniques: application and quality assurance. *Veterinary Cytology*, 47-72. <https://doi.org/10.1002/9781119380559.ch7>
23. Scott, H., Marti, J., & Witte, P. (2022). Fracture fixation methods: principles and techniques. In *Feline Orthopaedics* (pp. 61-87). CRC Press.
24. Sy, J., & Ang, L. C. (2018). Microtomy: cutting formalin-fixed, paraffin-embedded sections. *Biobanking: Methods and Protocols*, 269-278. https://doi.org/10.1007/978-1-4939-8935-5_23
25. Wu, R. I., Hatlak, K., & Monaco, S. E. (2021). Trends in cytopathology fellowship positions and vacancies over the past decade. *Journal of the American Society of Cytopathology*, 10(5), 471-476. <https://doi.org/10.1016/j.jasc.2021.05.005>